

A Study on Evaluation of Salivary Gland Tumors Diagnosed Using Computed Tomography (CT)

Manda Chandramouli¹, Aditya Nutakki², Aswini G³

¹Associate Professor, Department of Radiology, Gayatri Medical College, Visakhapatnam, Andhra Pradesh, India

²Assistant Professor, Department of Pathology, Gayatri Medical College, Visakhapatnam, Andhra Pradesh, India

³Assistant Professor, Department of Pathology, Gayatri Medical College, Visakhapatnam, Andhra Pradesh, India

Correspondence Author: Aditya Nutakki, Assistant Professor, Department of Pathology, Gayatri Medical College, Visakhapatnam, Andhra Pradesh, India

Type of Publication: Original Research Paper

Conflicts of Interest: Nil

Abstract

Background: Tumours of salivary glands are heterogenous in nature and represent with complex clinical and pathological features. When malignant tumours are concerned, the mucoepidermoid carcinoma, the cystic adenoid carcinomas are very amongst the commonly found cases. The present study was aimed to establish the different salivary gland pathologies diagnosed on radiological and histological basis.

Material and methods: The present study was conducted in the Department of Radiology during a period of 1 year. The study was conducted from August 2016 to September 2017. Patients elaborate history was obtained and all the patients underwent CT to confirm the radiological extent of salivary gland neoplasm. Biopsy of the sample was done to confirm the histopathological diagnosis. All the data obtained was arranged in a tabulated form and analysed using SPSS software.

Results: There were 24 malignant tumours of parotid gland, 4 in submandibular and 16 in minor salivary gland. Acinar cell carcinoma accounted for 50% of submandibular tumours. There were 37 benign tumours of

parotid gland, 16 in submandibular and 12 in minor salivary gland. 1 benign tumour was seen in sublingual salivary gland. Pleomorphic adenoma accounted for 86.5% of benign parotid tumours. . In case of malignant tumours they were clear in 23 and poor in 21 cases. The contour was smooth in 38 benign and 18 malignant tumours. The contour was irregular in 1 benign and 12 malignant tumours.

Conclusion: Salivary gland neoplasms are not commonly seen. Pleomorphic adenoma and mucoepidermoid carcinoma are the most commonly seen tumours of salivary gland. CT scan is useful in diagnosing tumours of salivary glands but it is difficult to differentiate malignant from benign tumours based of only on CT scan findings.

Keywords: Neoplasms, Mucoepidermoid, Pleomorphic

Introduction

In the head and neck region, salivary gland tumours correspond to approximately 3% of the lesions on this site and majority of them are of epithelial origin^{1,2}. They have varied presentations with varied etiology and various risk factors have been involved, although lack of information on the risk factors in medical records and there is

minimum importance given to tumorigenesis of salivary gland.³ Tumours of salivary glands are heterogenous in nature and represent with complex clinical and pathological features.⁴ As per the WHO (World Health organisation) the first histological classification of salivary gland neoplasms was given in 1972.⁵ With better understanding of behaviour and etiology of tumours the last edition of its classification was given in 2005 by WHO.⁶ The most frequently seen tumours are benign corresponding to 54-79% of the lesions and the malignant tumours account for 21-46% of the lesions.^{3,7,8} The most commonly seen salivary gland tumour that accounts for 50% of the all neoplasms occurring in the salivary gland is pleomorphic adenoma and the second most common tumour is Warthin's tumour which is seen in 4-14% cases. When malignant tumours are concerned, the mucoepidermoid carcinoma, the cystic adenoid carcinoma are very amongst the commonly found cases.^{9,10} The glands most frequently affected are the parotid gland and submandibular glands respectively. The minor salivary glands are generally affected by malignant tumours and nearly every tumour originating from the sublingual gland is malignant in nature.³ The present study was aimed to establish the different salivary gland pathology diagnosed on radiological and histological basis.

Materials and Methods

The present study was conducted in the Department of Radiology during a period of 1 year. The study was conducted from August 2016 to September 2017. Ethical committee clearance was obtained from the Institute's ethical board and all the subjects were informed about the study. The subjects were made to consent in their vernacular language before initiation of the study. Subjects belonging to ASA grade III or IV were excluded from the study and all the subjects unwilling to consent were also excluded. Patients elaborate history was

obtained and all the patients underwent CT to confirm the radiological extent of salivary gland neoplasm. Demographic details of all the subjects like age, gender and race were obtained and filled in a predesigned proforma. Biopsy of the sample was done to confirm the histopathological diagnosis. All the data obtained was arranged in a tabulated form and analysed using SPSS software. The results were expressed as percentage.

Results

In the present study a total of 110 cases were analysed. Majority of subjects were females. The mean age of the subjects was 35.78 +/-4.87 years.

Table 1 illustrates the distribution of malignant tumours. There were 24 malignant tumours of parotid gland, 4 in submandibular and 16 in minor salivary gland. No malignant tumor was seen in sublingual salivary gland. Pleomorphic adenocarcinoma accounted for 33.3% of malignant parotid tumours. The least common tumor was adenoid cystic carcinoma seen in 4.2% cases. Acinar cell carcinoma accounted for 50% of submandibular tumours. Adenoid cystic carcinoma accounted for 31.2% of tumours of minor salivary gland. The most commonly seen malignant tumour was acinar cell carcinoma followed by mucoepidermoid carcinoma and pleomorphic adenocarcinoma.

Table 2 illustrates the distribution of benign tumours. There were 37 benign tumours of parotid gland, 16 in submandibular and 12 in minor salivary gland. 1 benign tumour was seen in sublingual salivary gland. Pleomorphic adenoma accounted for 86.5% of benign parotid tumours. The least common tumor was Warthin's tumour seen in 13.5% cases. Pleomorphic adenoma accounted for 93.8% of submandibular tumours. Pleomorphic adenoma accounted for 91.7% of tumours of minor salivary gland. The most commonly seen

malignant tumour was Pleomorphic adenoma followed by Warthin's tumour.

Table 3 shows the features on CT imaging. There were 16 cases of benign tumour with necrosis and 5 cases of malignant tumours with necrosis. In 3 benign tumours and 22 malignant tumours calcification was seen on CT images. Cystic change was present in 10 benign and 9 malignant tumours. The margins were clear in 45 benign tumours and poor in 21 benign tumours. In case of malignant tumours they were clear in 23 and poor in 21 cases. The contour was smooth in 38 benign and 18 malignant tumours. The contour was irregular in 1 benign and 12 malignant tumours.

Discussion

Various studies have been done to demonstrate the epidemiology of benign and malignant salivary gland neoplasms.^{4,11,12} The presence of myoepithelial cells in the salivary glands is responsible for the different histological varieties of neoplasias.³ Studies reported in literature, have shown that majority of neoplasms whether benign or malignant in nature are seen in parotid gland. Palate is the most commonly affected site in case of minor salivary gland. Females are more frequently affected by salivary gland neoplasms. Benign tumours are commonly seen in third decade of life whereas malignant are seen during sixth decade. Mesenchymal tumours contribute for almost 1.9% to 5% of all the salivary gland neoplasms. According to Takahama *et al.* in a case series of 600 cases there were 95% of the tumours that were of epithelial origin, while the rest 5% were not of epithelial origin.¹³ In our study, there were 24 malignant tumours of parotid gland, 4 in submandibular and 16 in minor salivary gland. No malignant tumor was seen in sublingual salivary gland. Pleomorphic adenocarcinoma accounted for 33.3% of malignant parotid tumours. The least common tumor was adenoid cystic carcinoma seen in 4.2% cases. Acinar

cell carcinoma accounted for 50% of submandibular tumours. Adenoid cystic carcinoma accounted for 31.2% of tumours of minor salivary gland. The most commonly seen malignant tumour was acinar cell carcinoma followed by mucoepidermoid carcinoma and pleomorphic adenocarcinoma. These results of the study were similar to the study conducted by Kayembe *et al.*¹⁴, although according to some studies, the mucoepidermoid carcinoma was the most common malignant neoplasia.¹⁵ According to a study conducted by Tian *et al.*¹¹ and Li *et al.*¹⁶ the major salivary gland especially parotid are the site for salivary gland neoplasms. In the present study, there were 37 benign tumours of parotid gland, 16 in submandibular and 12 in minor salivary gland. 1 benign tumour was seen in sublingual salivary gland. Pleomorphic adenoma accounted for 86.5% of benign parotid tumours. The least common tumour was Warthin's tumour seen in 13.5% cases. Pleomorphic adenoma accounted for 93.8% of submandibular tumours. Pleomorphic adenoma accounted for 91.7% of tumours of minor salivary gland. The most commonly seen malignant tumour was Pleomorphic adenoma followed by Warthin's tumour. Some of the studies have shown that the mucoepidermoid carcinoma was the most frequent malignant tumour and whereas according to others the adenoid cystic carcinoma was the most commonly seen. These differences may have been due to variation in region, gender and race. As per the study conducted by Kin *et al.*, 7% of the cases that were histologically classified as malignant were benign according to CT findings.¹⁷

Conclusion

Salivary gland neoplasms are not commonly seen. Pleomorphic adenoma and mucoepidermoid carcinoma are the most commonly seen tumours of salivary gland. Parotid gland is the most frequently affected site for

neoplasms. Malignant tumours were most common in minor glands than benign tumours. CT scan is useful in diagnosing tumours of salivary glands but it is difficult to differentiate the malignant from benign tumours based only on CT scan findings.

References

1. Loyola AM, Araújo VC, Sousa SO, Araújo NS. Minor salivary gland tumours. A retrospective study of 164 cases in a Brazilian population. *Oral Oncol Eur F Câncer* 1995; 31B: 197-201.
2. Rivera-Bastidas H, Ocanto RA, Azevedo AM. Intraoral minor salivary gland tumours: a retrospective study of 62 cases in Venezuelan population. *J Oral Pathol Med* 1996; 25: 1-4.
3. Ellis GL, Auclair PL. Tumours of the Salivary Glands. *Atlas of Tumour Pathology*, Washington: Armed Forces Institute of Pathology; 1996. p.1-37.
4. de Oliveira FA, Duarte EC, Taveira CT, Maximo AA, de Aquino EC, Alencar RC, et al. Salivary gland tumor: a review of 599 cases in a Brazilian population. *Head and neck pathology*. 2009;3:271-5.
5. Eveson JW, Cawson RA. Salivary gland tumours. A review of 2410 cases with particular reference to histological types, site, age and sex distribution. *J Pathol*. 1985; 146:51-8.
6. Eveson JW. Salivary tumours. *Periodontol* 2000. 2011;57:150-9.
7. Eveson J W, Cawson RA. Salivary gland tumours. A review of 2410 cases with particular reference to histological types, site, age and sex distribution. *J Pathol* 1985; 14: 51-8.
8. Ribeiro KC, Kowalski LP, Saba LM, Camargo B. Epithelial salivary glands neoplasms in children and adolescents: a forty-four year experience. *Med Pediatr Oncol* 2002; 39: 594-600.
9. Figueiredo, CRLV, Amaral, RR, Pinho, MMMS, Freitas, JSA, Rolim, MLM, Souza, LB. Estudo epidemiológico de tumores benignos e malignos de glândula salivar – análise de 196 casos em Natal (RN). *Rev ABO Nac* 2001; 8: 343-8.
10. Ledesma-Montes C, Garces-Ortiz M. Salivary gland tumours in a Mexican sample: a retrospective study. *Med Oral* 2002; 7: 324-30.
11. Tian Z, Li L, Wang L, Hu Y, Li J. Salivary gland neoplasms in oral and maxillofacial regions: a 23-year retrospective study of 6982 cases in an eastern Chinese population. *International journal of oral and maxillofacial surgery*. 2010;39:235-42.
12. Lukšić I, Virag M, Manojlović S, Macan D. Salivary gland tumours: 25 years of experience from a single institution in Croatia. *Journal of cranio-maxillo-facial surgery* . 2012;40:e75-81.
13. Takahama A, Leon JE, de Almeida OP, Kowalski LP. Nonlymphoid mesenchymal tumors of the parotid gland. *Oral oncology*. 2008;44:970-4.
14. Kayembe MK, Kalengayi MM. Salivary gland tumours in Congo (Zaire). *Odontostomatol Trop* 2002; 25: 19-22.
15. Seifert G, Sobin L. The World Health Organization's Histological Classification of salivary gland tumors. A commentary on the second edition. *Cancer* 1992; 70: 379-85.
16. Li LJ, Li Y, Wen YM, Liu H, Zhao HW. Clinical analysis of salivary gland tumor cases in West China in past 50 years. *Oral oncology*. 2008;44:187-92.
17. Kim KH, Sung MW, Yun JB, Han MH, Baek CH, Chu KC, Kim JH, Lee KS. The significance of CT scan or MRI in the evaluation of salivary gland tumors. *Auris Nasus Larynx*. 1998 Dec 1;25(4):397-402.

Table 1: Distribution of malignant tumors according to histology and site

Histology	Parotid (N/%)	Submandibular (N/%)	Sublingual (N/%)	Minor (N/%)	Total (N/%)
Adenoid cystic carcinoma	1(4.2%)	1(25%)	0	5(31.2%)	7(15.9%)
Acinar cell carcinoma	5(20.8%)	2(50%)	0	3(18.7%)	10(22.7%)
Mucoepidermoid carcinoma	5(20.8%)	0	0	4(25%)	9(20.5%)
Adenocarcinoma	2(8.3%)	1(25%)	0	3(18.7%)	6(13.6%)
Squamous cell carcinoma	3(12.5%)	0	0	0	3(6.8%)
Pleomorphic adenocarcinoma	8(33.3%)	0	0	1(6.2%)	9(20.5%)
Total	24(100%)	4 (100%)	0	16 (100%)	44(100%)

Table 2: Distribution of benign tumors according to histology and site

Histology	Parotid (N/%)	Submandibular (N/%)	Sublingual (N/%)	Minor (N/%)	Total (N/%)
Pleomorphic adenoma	32(86.5%)	15(93.8%)	1(100%)	11(91.7%)	59(89.4%)
Warthin's tumor	5(13.5%)	1(6.2%)	0	0	6(9.1%)
Canalicular adenoma	0	0	0	1	1(1.5%)
Total	37 (100%)	16(100%)	1(100%)	12(100%)	66(100%)

Table 3: Imaging features of benign and malignant tumours

Features	Variation	Benign (N=66)	Malignant (N=44)	P Value
Contour	Smooth	38	18	<0.05
	Lobulated	27	14	
	Irregular	1	12	
Margin	Clear	45	23	<0.05
	Poor	21	21	
Cystic change	Present	10	9	0.07
	Absent	56	35	0.09
Calcification	Present	3	22	
	Absent	63	22	
Necrosis	Present	16	5	0.30
	Absent	47	39	



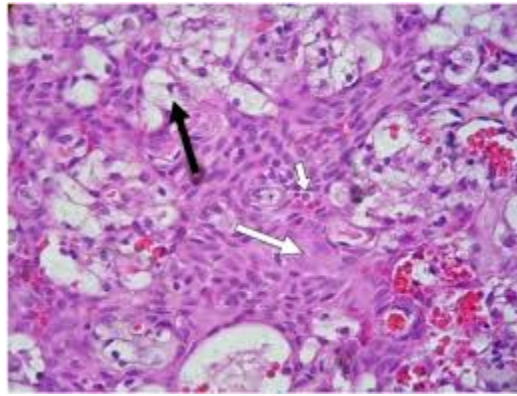

Low grade mucoepidermoid carcinoma with cystic spaces and mucous tumor cells

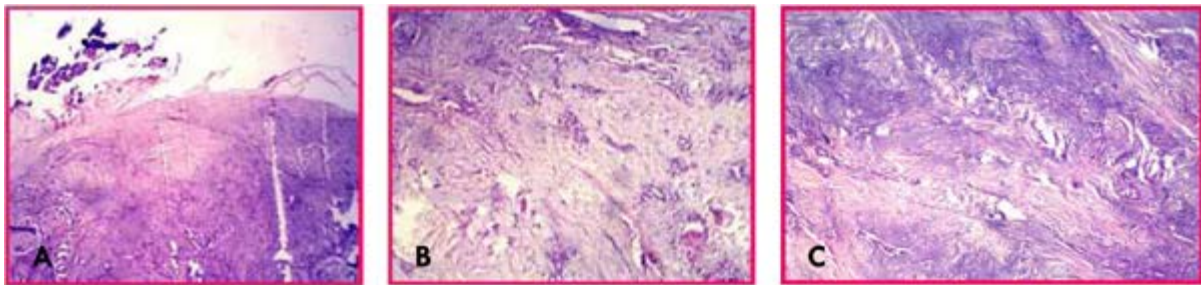

Fig: A - Tissue lined by incomplete fibrous capsule. B- Epithelial cells with nests and cords. C-Myxoid and condroid areas from predominant part.



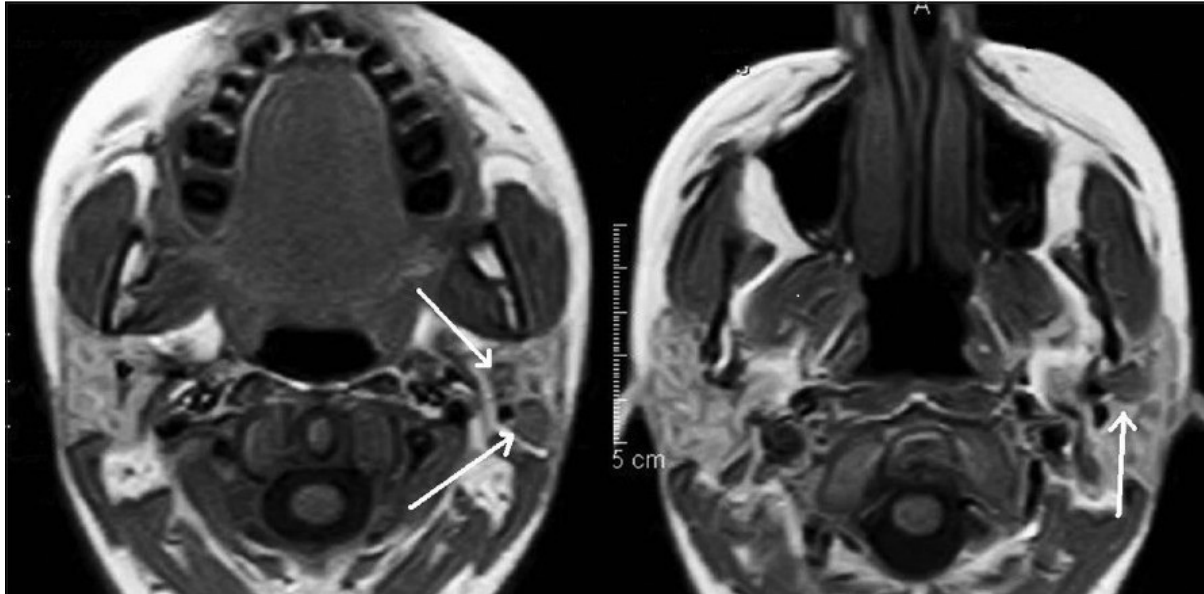

CT diagnosing tumours of salivary glands.